

Review

Open Access



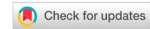

Reviewing immunosuppressive regimens in animal models for vascularized composite allotransplantation

Aline Yen Ling Wang¹, Charles Yuen Yung Loh²

¹Center for Vascularized Composite Allotransplantation, Chang Gung Memorial Hospital, Taoyuan 333, Taiwan.

²St Andrew's Center for Burns and Plastic Surgery, Chelmsford CMI 7TH, UK.

Correspondence to: Dr. Aline Yen Ling Wang, Center for Vascularized Composite Allotransplantation, Chang Gung Memorial Hospital, 5, Fu-Hsing Street, Gueishan, Taoyuan 333, Taiwan. E-mail: aline2355@yahoo.com.tw

How to cite this article: Wang AYL, Loh CYY. Reviewing immunosuppressive regimens in animal models for vascularized composite allotransplantation. *Plast Aesthet Res* 2018;5:10. <http://dx.doi.org/10.20517/2347-9264.2017.90>

Received: 4 Dec 2017 First Decision: 25 Feb 2018 Revised: 6 Mar 2018 Accepted: 7 Mar 2018 Published: 13 Mar 2018

Science Editor: Raman C. Mahabir Copy Editor: Jun-Yao Li Production Editor: Cai-Hong Wang

Abstract

The development of vascularized composite allotransplantation (VCA) and its clinical need has led to the need for more animal models to study and perform the research required to further this specialty in terms of functional recovery and immunomodulatory improvements. Much of the animal models are reported in individual series in the literature but there has not been a review as such of these models. Here we present a compilation of the animal models reported in the literature thus far in VCA. A comprehensive review of the literature was performed for any studies which involved the use of animal models in various aspects of VCA research. The models were organized according to the type of VCA transplant, whether they were orthotopic or heterotopic, immunosuppressive regimen each study used and investigation purpose. Twenty-one facial transplant models were reported, 3 abdominal wall transplants, 4 penile transplantations, 21 uterus transplantations, 12 hindlimb transplantations and 4 myocutaneous flap transplantation animal models were reported. Primates, swine, rats, mice, rabbits, sheep and dog animal models in VCA were also reported. The most used immunosuppressive drugs are calcineurin inhibitor such as cyclosporin A and tacrolimus in these VCA animal models. They can significantly suppress lymphocyte function by blocking the phosphatase activity of calcineurin of lymphocytes. They are sometimes used combined with mycophenolate mofetil or steroids or antilymphocyte serum. The review of existing animal models will allow further research to be focused in other areas of VCA where there is a current paucity of literature. The immunosuppressive regimens used in each animal model can also be reviewed to determine which regimen works in which type of animal model which will save time and resources for future research.

Keywords: Animal models, vascularized composite allotransplantation, immunosuppressive regimens



© The Author(s) 2018. **Open Access** This article is licensed under a Creative Commons Attribution 4.0 International License (<https://creativecommons.org/licenses/by/4.0/>), which permits unrestricted use, sharing, adaptation, distribution and reproduction in any medium or format, for any purpose, even commercially, as long as you give appropriate credit to the original author(s) and the source, provide a link to the Creative Commons license, and indicate if changes were made.



INTRODUCTION

Vascularized composite allotransplantation (VCA) is an up and coming clinical modality in the realm of reconstructive microsurgery. Being able to replace tissues like for like *en bloc* is absolutely crucial and empowers the surgeon to achieve the most optimal outcome. However, the greater goal of VCA is the ability of the reconstructive surgeon to not only restore form but also function. Functional restoration could arguably be the epitome of reconstruction where the quality of lives are improved not only from external appearance but rather also allow the patients to get back to their activities of daily living.

Trauma remains a significant burden in today's society with many resulting in soft tissue defects. Other causes of soft tissue defects include congenital deformities and neoplastic conditions. Much of the previous methods for reconstruction include prosthesis or sequential flaps that obliterate and attempted to restore the form of a tissue defect. However, this is often inadequate and is lacking in function. VCA differs from solid organ transplantation (SOT) where tissues of varying antigenicity are transplanted *en bloc*. This results in issues of varying rejection rates. In particular, skin which is often a component of VCA transplants such as the hand and face has the highest antigenicity of all body tissue types^[1]. As such, rejection faced by skin component is high and the recipient or patient is dependent on a high constant level of immunosuppression. Skin contains dendritic cells such as Langerhans cells that have strong immunogenic properties and it has been shown that some of these cells of donor origin reside in the epidermis decades after the transplantation^[2].

Chronic immunosuppression itself carries deleterious effects in the long run. Patients face opportunistic infections and an increased risk of malignancy from the decreased immunity that is usually present to prevent and take on a surveillance role. As such, one has to carefully weigh up the pro and cons when deciding the perform VCA on a patient. The patient should also be able to finance a lifelong requirement of immunosuppressive drugs which are often costly and have a high dropout rate due to the side effects.

Much of the research at present in VCA is on better improving the safety profile of such procedures, especially with the need for the improvement in immunosuppressive regimens. By decreasing our reliance on immunosuppressive drugs, we increase the acceptability of such a procedure as the downside of immunosuppression can be deleterious. The ultimate goal in transplant science would be to achieve allograft tolerance. Tolerance to an allograft is a phenomenon where the recipient body does not recognize the foreign antigens from the donor and hence will accept the graft. Immunosuppressive drugs can hence be reduced or even omitted. In order for this process to occur, immunological manipulation and re-education of the recipient's immune system has to occur. Several strategies already show promise in this respect and will be discussed in this article. Varying tissue types also have varying levels of inducibility with regards to tolerance formation. In particular, due to the varying tissue types of differing antigenicity in VCA, tolerance is often difficult to achieve.

A brief history of VCA

VCA has come a long way since its first conception back in AD 348. It has always been a goal of mankind to be able to replace like with like where allograft transplantation *en bloc* of a gangrenous leg of an elder church sacristan was performed by two brothers known as the miracle of Cosmas and Damian^[3]. Previously known as composite tissue allotransplantation (CTA), VCA in the past started off with transplantation between identical twins which obviated the need for immunosuppression, which is the bane of VCA and is a focus of intense research at present.

The first-hand allotransplantation was performed in 1964 in Ecuador where a first generation drug regimen was provided. This included steroids and azathioprine initially. However, the hand allograft still was rejected 2 weeks later. Allografted tendons had been performed using non-vascularized techniques to

replace lost or nonfunctional upper extremity flexor tendons but end results were unacceptable due to the lack of viability of the grafts resulting in rupture as well. With the limited knowledge in immunological manipulation and the adverse effects that happened, further VCA cases were put on hold. It was not until the discovery and development of cyclosporin A during kidney transplantation that it was applied to VCA in the 1980s where immunosuppression finally became more effective. The first successful hand transplant then was carried out in 1998 in France. However, the patient refused to adhere to the immunosuppressive regimen due to personal reasons and compliance issues and hence the arm was again amputated almost 3 years after surgery. The first vascularized tendons were performed by Guimberteau *et al.*^[4] where two allotransplantations of digital flexor tendon apparatus were collected from a living nonrelated donor and from a deceased donor. The tendons were then revascularized using the recipient's ulna vessels and ultimately received acceptable using multiple doses of cyclosporin A^[5]. The first successful face transplant occurred in 2005^[6] and since then, several countries have followed suit.

An overview of clinical VCA cases to date

Only a few specialized centers in the world with the capability and infrastructure for performing a VCA procedure. As such, an important source of data is the International Registry on Hand and Composite Tissue Transplantation (IRHCTT), which is a voluntary registry that collects clinical information on VCAs. The most recent report of the IRHCTT was published in 2010 and provides follow-up data on 49 hand transplants in 33 patients. Thus far, there have been 89 hand transplants performed since 1998. The United States currently has the largest number of cases, followed by China and Poland.

TYPES OF VCA ANIMAL MODELS REPORTED

Face transplant models

A variety of animal models have been used in VCA experiments with the majority being orthotopic face transplants. The animal models were performed in animals such as primates, swine, sheep, canine, rabbit, rats and mice. Different compositions of face allograft comprising of bone, nerve and soft tissue in each animal model have been reported in the literature which has varying levels of antigenicity. As such, each report has used varying types of immunosuppression, which is also dependent on the response of each animal type and to the type of immunosuppressive drug. The transplantation of each allograft can be considered orthotopic if the graft replaces the original site of the donor, i.e., the face, or heterotopic if the allograft is placed in a distant site different from the original area. Orthotopic transplants in these animal models are mostly for assessing not only the rejection process but also the functional restoration of the allograft. Heterotopic allografts, however, are used more for assessing the degree of rejection but normally do not carry an assessment of functional recovery.

In a primate model, heterotopic transfer of a facial transplant including the mandible was transferred from MHC mismatched M fascicularis monkeys. Anti-thymocyte globulin (ATG) was used as an induction regimen with tacrolimus and rapamycin in combination as a maintenance regimen.

Two reports using swine and sheep models were used with facial allografts including bone. However, no immunosuppression was used in these models and was more for the surgical technique of producing such models.

Four canine models were used in mismatched donors to beagle dog recipients. All reports were orthotopic and involved a hemifacial transplantation. With these reports, 2 reports utilized cyclosporine and steroids as maintenance immunosuppression. Two other reports used tacrolimus as maintenance immunosuppression and with 1 report using tacrolimus only for 7 days. One report in a rabbit model used a face and scalp transplantation model with no immunosuppression.

Eleven rat animal models for face transplant were reported in the literature. Nine of the reports were allografts and 2 were syngeneic. Ten reports were orthotopically transferred and 1 with heterogenic transplantation. Various face transplant components were reported ranging from ear, scalp, face, mystacial pad or mandible with tongue transplantation. A combination of cyclosporin A or tacrolimus was used in these animal models. Four of these reports had nerve coaptation which looked at the functional recovery in allograft especially using mystacial pad transplantation.

Two reports of murine orthotopic face transplant were reported with either a hemiface or ear allograft. No immunosuppressive regimens were used in these reports with more focus on the surgical technique of transferring an ear or hemiface. The information is presented in [Table 1](#).

Abdominal wall transplantation models

Abdominal wall transplantation comprising of various tissue types also constitutes a vascularized composite allotransplantation model. All reported models thus far have been carried out in rats across MHC mismatched rats from Brown-Norway to Lewis rats. The abdominal wall transplants were orthotopic with 2 hemi-abdominal wall transplants and 1 with the inclusion of a hindlimb transplant. One report had a total abdominal wall allograft transplanted. Anti-lymphocyte serum was used in 2 of the reports for induction therapy. Two reports utilized cyclosporine and 1 in combination with adipocyte derived stem cells intravenously. The models do not include all nerve anastomoses and mixed chimerism all at once. The information is presented in [Table 2](#).

Penile transplantation models

Penile allograft transplantation models have been described in four articles, all of which have been performed in rats. Two studies were syngeneic rats, 1 of which was orthotopic and 1 heterotopic. These studies were focused on the surgical model and being syngeneic grafts, no immunosuppression was used. Anastomosis of the penile artery and vein was key in each model and ensuring the conduit of the urethra was restored. The other 2 studies used allografts and heterotopically transplanted penile grafts. One of the studies used tacrolimus and the other cyclosporin A. The information is presented in [Table 3](#).

Uterus transplantation models

Uterus transplantation has been touted as a method of restoring fertility but functionally must perform as required. Three articles report uterus transplantations in primates, 7 in sheep, 2 in rabbits, 6 in rats and 3 in murine models. The function of the transplanted uterus was tested in rabbits, rats and mice which were successful in 3 of the studies. In primate uterus transplantation, various types of immunosuppressive regimens were used including tacrolimus, mycophenolate mofetil and methylprednisolone as maintenance regimens. Another protocol utilized ATG as an induction agent followed by tacrolimus and corticosteroids as maintenance. The information is presented in [Table 4](#).

Hindlimb transplantation models

Hindlimb transplantation has been a model to mimic hand transplantation where components of bone, muscle, nerve, fat and skin are included in a hindlimb. The animal models demonstrated here to explore the feasibility of modulating the immunosuppressive regimen in improving the viability of hindlimb transplants. When transplanted orthotopically, they also serve as a model to assess the functional recovery of the hindlimb when used for gait. The nerve recovery is crucial in improving the function of the transplanted allograft. The information is presented in [Table 5](#).

Myocutaneous tissue transplantation models

Soft tissue alone with varying tissue types including fat, connective tissue and muscle are collectively known as myocutaneous flaps in free flap transplantation. The varying antigenicity of the tissue types is what

Table 1: Facial animal models

	Allo-transplantation	Approach	Graft	Regimen	References
Primate	Mismatched donor to recipient M. fascicularis monkey	Heterotopic	Mandibular OMC	ATG (10 to 20 mg/kg/day) induction with tacrolimus (0.2 to 0.1 mg/kg/day) and rapamycin (0.05 increased to 0.2 mg/kg/day) maintenance	[7]
Swine	Pig autotransplant	Orthotopic	Le-Fort-based maxilloface	No immunosuppression	[8]
Sheep	N/A	N/A	Hemifacial and auricle	N/A	[9]
Canine	Mongrel to Beagle dog	Orthotopic	Hemiface and scalp	CSA (6-18 mg/kg/day) and steroid methylprednisolone (4-8 mg/kg/day)	[10]
Canine	Mismatched donor to recipient Beagle dog	Orthotopic	Hemiface and scalp	Tacrolimus 2 mg/kg/day for 7 days	[11]
Canine	Mismatched donor to recipient Beagle dog	Orthotopic	Hemiface	CSA (4 mg/kg/day)	[12]
Canine	Mismatched donor to recipient Beagle dog	Orthotopic	Mandibular hemijoint	Tacrolimus 1 mg/kg/day maintenance	[13]
Rabbit	NZB to NZW	Orthotopic	Facial and scalp	No immunosuppression	[14]
Rat	BN to LEW	Orthotopic	Mystacial pad	CSA 16 mg/kg on POD 1-14, 13 mg/kg on POD 15-80, then 10 mg/kg maintenance	[15]
Rat	BN to LEW	Orthotopic	Face and scalp	CSA 16 mg/kg/day, tapered to 2 mg/kg in 4 weeks and maintained	[16]
Rat	LEW syngeneic	Heterotopic	Hemiface with mandible and Tongue	No immunosuppression	[17]
Rat	BN to LEW	Orthotopic	Auricle	CSA 16 mg/kg/day for 2 weeks and tapered to 8 mg/kg/day for 2 weeks	[18]
Rat	BN to LEW	Orthotopic	Hemifacial with mystacial region	Tacrolimus 8 mg/kg/day, tapered to 2 mg/kg/day in 4 weeks	[19]
Rat	BN to Wistar	Orthotopic	Hemiface	CSA 16 mg/kg/day for 7 days, tapered to 2 mg/kg/day for 23 days	[20]
Rat	BN to LEW	Orthotopic	Auricle	CSA 16 mg/kg/day in first week, tapered to 8 mg/kg/day and maintained for 2 weeks, then 4 mg/kg maintained	[21]
Rat	LEW syngeneic	Orthotopic	Ear	No immunosuppression	[22]
Rat	Lew-BN to Wistar-Lew	Orthotopic	Mystacial pad	Tacrolimus 6 mg/kg/day in first week, tapered to 4 mg/kg/day in second week, then 2 mg/kg/day maintained	[23]
Rat	Lew-BN to LEW	Orthotopic	Hemiface with ear and scalp	CSA 16 mg/kg/day in first week, tapered to 2 mg/kg/day over 4 weeks and maintained	[24]
Rat	BN to LEW	Orthotopic and heterotopic	Hemiface and scalp	CSA 8 mg/kg on POD 1-2, 6 mg/kg on POD 3-6, 4 mg/kg on POD 7-30, 2 mg/kg on POD 31-42	[25]
Murine	BALB/c to B6	Orthotopic	Myocutaneous hemiface	No immunosuppression	[26]
Murine	BALB/c to B6	Orthotopic	Ear	No immunosuppression	[27]

NZW: New Zealand White; NZB: New Zealand Black; BN: Brown Norway; LEW: Lewis; B6: C57BL/6; CSA: cyclosporin A; ATG: anti-thymocyte globulin; OMC: osteomyocutaneous; POD: postoperative day; N/A: not available

Table 2: Abdominal wall animal models

	Allo-transplantation	Approach	Graft	Regimen	References
Rat	BN to LEW	Orthotopic	Hemi-abdominal	ALS 2.5 mg induction, each CSA 16, 10 and 5 mg/kg/day for 10 days	[28]
Rat	BN to LEW	Orthotopic	Total abdominal wall	Tacrolimus 0.5 mg/kg/day maintained	[29]
Rat	BN to LEW	Orthotopic and heterotopic	Hemi-abdominal with hindlimb	ALS 2.5 mg induction, CSA 16 mg/kg/day for 10 days and 3 doses of ADSC (2×10^6)	[30]

BN: Brown Norway; LEW: Lewis; CSA: cyclosporin A; ALS: antilymphocyte serum; ADSC: adipose-derived stem cell

constitutes the unique response directed against vascularized composite allotransplantations. Two swine models were reported with the use of gracilis myocutaneous flaps and fasciocutaneous flap transfers. One study had no immunosuppression and another had total body radiation with cyclosporin A maintenance therapy. One study utilized the transfer of the rectus abdominus myocutaneous flaps in syngeneic beagles without any immunosuppression as a model. One study utilized a combination of heart transplantation with an

Table 3: Penile animal models

	Allo-transplantation	Approach	Graft	Regimen	References
Rat	SD19 autotransplant	Original region	Penis	No immunosuppression	[31]
Rat	SD19 autotransplant	Transferred to groin region	Penis	No immunosuppression	[32]
Rat	BN to LEW	Heterotopic	Penis	Tacrolimus 0.6 mg/kg/day maintained	[33]
Rat	Lew-BN to LEW	Heterotopic	Penis	CSA 16 mg/kg/day tapered to 2 mg/kg/day in 4 weeks, then maintained	[34]

BN: Brown Norway; LEW: Lewis; CSA: cyclosporin A; SD 19: Sprague-Dawley rats

Table 4: Uterus animal models

	Allo-transplantation	Approach	Graft	Regimen	References
Primate	M. fascicularis monkey autotransplant		Uterus	No immunosuppression	[35]
Primate	Mismatched M. fascicularis monkey	Orthotopic	Uterus	Tacrolimus 0.3 mg/kg/day, MMF 20-10 mg/kg/day, and methylprednisolone 10-2 mg/day maintained	[36]
Primate	Mismatched olive baboons	Orthotopic	Uterus	ATG 10 mg/kg induction, followed by tacrolimus 0.1 mg/kg/day, Corticosteroids 60-5 mg/kg and MMF 50 mg/kg	[37]
Sheep	Swedish wool sheep autotransplant	Orthotopic	Uterus	No immunosuppression	[38]
Sheep	Sheep autotransplant		Uterus	No immunosuppression	[39]
Sheep	Sheep autotransplant	Orthotopic	Uterus	No immunosuppression	
Sheep	Mismatched sheep	Heterotopic	Whole uterus	No immunosuppression	[40]
Sheep	Mismatched Romney marsh sheep	Orthotopic	Uterus	CSA 2-5 mg/kg/day maintained and prednisone 2 mg/kg/day for 2 weeks	[41]
Sheep	Mismatched sheep	Orthotopic	Uterus	ATG 50 mg induction, followed by tacrolimus 0.02 mg/kg/day, methylprednisolone 40 mg/day and MMF 1.5 g/day	[42]
Sheep	Mismatched limousine sheep	Orthotopic	Uterus	CSA 10 mg/kg/day and MMF 3 g/day, both on POD 7, 14, 28, 42, 56, methylprednisolone 40 mg on POD 1-7	[43]
Rabbit	NZW allotransplant	Orthotopic	Uterus	Prednisolone 10 mg was given for 3 days following the "spikes" alongside an increase in tacrolimus dose from 500 to 1 g twice/day	[39]
Rabbit	Mismatched NZW	Orthotopic	Uterus	Tacrolimus 500 µg twice daily postoperatively; embryo transfer	[44]
Rat	LEW syngeneic	Heterotopic	Uterus	No immunosuppression	[45]
Rat	LEW syngeneic	Orthotopic	Uterus	No immunosuppression	[46]
Rat	BN to DA	Heterotopic	Whole uterus and ovaries	No immunosuppression	[47]
Rat	BN to LEW	Orthotopic	Uterus	CSA 10 mg/kg/day maintained	[48]
Rat	BN to LEW	Orthotopic	Uterus	Tacrolimus 0.5 mg/kg/day pump maintained	[49]
Rat	Virgin Dark Agouti to virgin LEW	Orthotopic	Uterus	Tacrolimus 0.5 mg/kg/day maintained; male SD rats of proven fertility were used for mating	[50]
Murine	F1-hybrids of inbred female C57BL/6 X CBA/ca syngeneic	Heterotopic	Right uterine horn and the cervix	No immunosuppression; embryo transfer	[51]
Murine	B6 syngeneic	Orthotopic	Ovarian	No immunosuppression	[52]
Murine	F1-hybrids of C57BL/6 X CBA/ca to B6	Heterotopic	Right uterine horn and the cervix	CSA 20 mg/kg/day	[53]

BN: Brown Norway; LEW: Lewis; CSA: cyclosporin A; DA: Sprague-Dawley; MMF: mycophenolate mofetil; NZW: New Zealand White

abdominal musculocutaneous flap. The combination of two models is particularly interesting which confers a high degree of morbidity in the animal. In the rat study, maintenance was carried out with cyclosporin A after the inclusion of the heart transplantation. The information is presented in [Table 6](#).

CONCLUSION

The summary of the findings in this article demonstrates the various VCA models reported in the literature before. In order to carry our further experiments and determine the future of allotransplantation, animal models summarized in this article will hopefully shed light on the future directions for research and where

Table 5: Hindlimb animal models

	Allo-transplantation	Approach	Graft	Regimen	References
Primate	Mismatched donor to recipient M. fascicularis monkey	Orthotopic	Sensate osteomyocutaneous radial forearm flap	Tacrolimus 1 mg/kg and mycophenolate mofetil 20 mg/kg; both every 12 hour, methylprednisolone 15 mg/kg for 3 days followed by 7.5 mg/kg for 2 days and a 50% reduction every 2 days until the dose was 1 mg/kg	[54]
Swine	White pig autotransplant	Heterotopic	Whole forelimb	No immunosuppression	[55]
Swine	Mismatched newborn swine	Heterotopic	Newborn knee	No immunosuppression	[56]
Swine	Mismatched donor to recipient pigs	Heterotopic	Skeletal graft consisting of the tibia, fibula, knee joint, distal femur, and surrounding muscles	No immunosuppression	[57]
Swine	Mismatched donor to recipient pigs	Orthotopic	Osteomyocutaneous forearm flap	No immunosuppression	[58]
Swine	Mismatched donor to recipient pigs	Orthotopic	Radial forelimb osteomyocutaneous flap	No immunosuppression	[59]
Rabbit	NZW autotransplant	Orthotopic	Whole knee joint	No immunosuppression	[60]
Rat	N/A	N/A	Cremaster muscle and pubic bone flap	N/A	[61]
Rat	ACI to WF	Heterotopic	Hindlimb osteomyocutaneous	TBI 600 cGy prior to 1 dose of BMC 10^6 cells/kg with tacrolimus 1 mg/kg/day for 10 days and ALS 5 mg on POD10	[62]
Rat	WF to LEW	Orthotopic	Simultaneous dual-surgeon hindlimb	No immunosuppression	[63]
Rat	BN to LEW	Orthotopic	Vascularized elbow	CSA 16 mg/kg/day for first week, tapered to 2 mg/kg/day, then maintenance	[64]
Rat	Lewis-BN to LEW	Orthotopic	IBOMC flap	CSA 16 mg/kg/day in 1st week, tapered to 8 mg/kg/day in 2nd week, to 4 mg/kg/day in 3rd week and to 2 mg/kg/day in 4th week and maintained	[65]

NZW: New Zealand White; BN: Brown Norway; LEW: Lewis; CSA: cyclosporin A; POD: postoperative day; N/A: not available; WF: Wistar-Furth; BMC: bone marrow cells; IBOMC: iliac bone osteomusculocutaneous

Table 6: Myofasciocutaneous animal models

	Allo-transplantation	Approach	Graft	Regimen	References
Swine	Mismatched donor to recipient MGH miniature swine	Heterotopic	Gracilis myocutaneous flap	No immunosuppression	[66]
Swine	Mismatched donor to recipient MGH miniature swine	Heterotopic	Fasciocutaneous flap	TBI 100 cGy and CD3-IT conditioning prior to 3 doses of HCT 15×10^9 cells/kg with CSA (target trough 400-800 ng/mL) for 45 days	[67]
Canine	Beagles autotransplant	Transferred to groin region	Myocutanenous rectus flap	No immunosuppression	[68]
Rat	WKY heart and LEW VCA to F344	Heterotopic heart and orthotopic VCA	Heart and abdominal musculocutaneous flap	CSA 5 mg/kg/day every other day for 10 days after heart transplant	[69]

LEW: Lewis; CSA: cyclosporin A; TBI: total body irradiation; CD3-IT: CD3-immunotoxin; HCT: hematopoietic cell transplantation; F344: Fischer 344; WKY: Wistar Kyoto

further focus can be emphasized. Experimental animal surgical models can be difficult to perform and such research in VCA should be best collaborated with both clinicians and surgeons who can perform the difficult animal models, as well as basic scientists to further developments in this specialty.

Many of the immunosuppressive regimens used thus far involve an induction agent such as anti-thymocyte globulin or total body radiation which preconditions the host's immune system in preparation for a chance of engraftment of donor antigens. In particular, the phenomenon of chimerism is particularly seen in VCA research where the transfer of vascularized bone marrow, in long bones in particular, mediates a constant exchange of cells such as regulatory T cells which serve to protect the allograft. A particular preference for cyclosporin A, tacrolimus and steroids were seen across each animal model - quite so due to their

widespread availability and immunosuppressive capabilities. They mediate and protect the allograft from being attacked by host defense mechanisms which would destroy the graft otherwise.

DECLARATIONS

Authors' contributions

Wang AYL and Loh CYY were both involved in data collection, drafting of the manuscript, analysis of data, the second review of data, statistical analysis, ensuring data fidelity and manuscript review.

Financial support and sponsorship

None.

Conflicts of interest

There are no conflicts of interest.

Patient consent

Not applicable.

Ethics approval

Not applicable.

Copyright

© The Author(s) 2018.

REFERENCES

- Murray JE. Organ transplantation (skin, kidney, heart) and the plastic surgeon. *Plast Reconstr Surg* 1971;47:425-31.
- Thaunat O, Badet L, Dubois V, Kanitakis J, Petruzzo P, Morelon E. Immunopathology of rejection: do the rules of solid organ apply to vascularized composite allotransplantation? *Curr Opin Organ Transplant* 2015;20:596-601.
- Kahan BD. Cosmas and Damian revisited. *Transplant Proc* 1983;15:2211-6.
- Guimberteau JC, Baudet J, Panconi B, Boileau R, Potaux L. Human allotransplant of a digital flexion system vascularized on the ulnar pedicle: a preliminary report and 1-year follow-up of two cases. *Plast Reconstr Surg* 1992;89:1135-47.
- Petit F, Minns AB, Dubernard JM, Hettiaratchy S, Lee WP. Composite tissue allotransplantation and reconstructive surgery: first clinical applications. *Ann Surg* 2003;237:19-25.
- Dubernard JM, Lengelé B, Morelon E, Testelin S, Badet L, Moure C, Beziat JL, Dakpé S, Kanitakis J, D'Hauthuille C, El Jaafari A, Petruzzo P, Lefrançois N, Taha F, Sirigu A, Di Marco G, Carmi E, Bachmann D, Cremades S, Giraux P, Burloux G, Hequet O, Parquet N, Francès C, Michallet M, Martin X, Devauchelle B. Outcomes 18 months after the first human partial face transplantation. *N Engl J Med* 2007;357:2451-60.
- Silverman RP, Banks ND, Detolla LJ, Shipley ST, Panda A, Sanchez RA, Azimzadeh AM, Pierson RN 3rd, Wang D, Rodriguez ED, Holton LH 3rd, Bartlett ST. A heterotopic primate model for facial composite tissue transplantation. *Ann Plast Surg* 2008;60:209-16.
- Santiago GF, Susarla SM, Al Rakan M, Coon D, Rada EM, Sarhane KA, Shores JT, Bonawitz SC, Cooney D, Sacks J, Murphy RJ, Fishman EK, Brandacher G, Lee WP, Liacouras P, Grant G, Armand M, Gordon CR. Establishing cephalometric landmarks for the translational study of Le Fort-based facial transplantation in Swine: enhanced applications using computer-assisted surgery and custom cutting guides. *Plast Reconstr Surg* 2014;133:1138-51.
- Uygun S, Ozturk C, Kwiecien G, Djohan R, Siemionow M. Sheep hemifacial and auricular transplantation models: an anatomic study. *Ann Plast Surg* 2014;72:469-74.
- Shengwu Z, Qingfeng L, Hao J, Banich J, Kaiding F, Benson C, Huiyong W, Danning Z, Bing G, Qinxiu L, Lujia T, Tao Z, Yuping L, Tisheng Z. Developing a canine model of composite facial/scalp allograft transplantation. *Ann Plast Surg* 2007;59:185-94.
- Lee KM, Eun SC. Experimental canine facial transplantation. *Transplant Proc* 2014;46:1208-11.
- Eduardo Bermú Dez L, Santamaría A, Romero T, Calderó DF. Experimental model of facial transplant. *Plast Reconstr Surg* 2002;110:1374-5.
- Höhnke C, Russavage JM, Subbotin V, Lull R, Starzl TE, Sotereanos GC. Vascularized composite tissue mandibular transplantation in dogs. *Transplant Proc* 1997;29:995.
- Baek RM, Eun SC, Heo CY, Chang H. Experimental facial transplantation surgery. *J Craniofac Surg* 2010;21:648-51.
- Washington KM, Solari MG, Sacks JM, Horibe EK, Unadkat JV, Carvell GE, Simons DJ, Lee WP. A model for functional recovery and cortical reintegration after hemifacial composite tissue allotransplantation. *Plast Reconstr Surg* 2009;123:S26-33.
- Ulusal BG, Ulusal AE, Ozmen S, Zins JE, Siemionow MZ. A new composite facial and scalp transplantation model in rats. *Plast Reconstr Surg* 2003;112:1302-11.
- Kulahci Y, Siemionow M. A new composite hemiface/mandible/tongue transplantation model in rats. *Ann Plast Surg* 2010;64:114-21.
- Ulusal AE, Ulusal BG, Hung LM, Wei FC. Establishing a composite auricle allotransplantation model in rats: introduction to transplantation of facial subunits. *Plast Reconstr Surg* 2005;116:811-7.
- Landin L, Cavadas PC, Gonzalez E, Rodriguez JC, Caballero A. Functional outcome after facial allograft transplantation in rats. *J Plast Reconstr Aesthet Surg* 2008;61:1034-43.
- Climov M, Măciuceanu Zarnescu MB, Ștefănescu A, Zamfirescu D, Lascăr I. Learning curve in hemifacial transplantation in rats. *Chirurgia*

- (Bucur) 2013;108:234-40.
21. Ulusal BG, Ulusal AE, Wei FC. Long-term outcomes of composite auricle as a neurosensorial facial subunit allotransplant. *Ann Plast Surg* 2009;62:311-6.
 22. Chiu DT, Ascherman JA, Patsis MC. Rat ear transplantation: a feasibility study. *J Reconstr Microsurg* 1993;9:33-8.
 23. Landin L, Cavadas PC, Gonzalez E, Caballero-Hidalgo A, Rodriguez-Perez JC. Sensorimotor recovery after partial facial (mystacial pad) transplantation in rats. *Ann Plast Surg* 2009;63:428-35.
 24. Demir Y, Ozmen S, Klimczak A, Mukherjee AL, Siemionow M. Tolerance induction in composite facial allograft transplantation in the rat model. *Plast Reconstr Surg* 2004;114:1790-801.
 25. Ramirez AE, Lao WW, Wang YL, Cheng HY, Wei FC. Two-stage face transplantation: a new concept in vascularized composite allotransplantation. *Microsurgery* 2015;35:218-26.
 26. Sucher R, Lin CH, Oberhuber R, Kern B, Zheng XX, Zelger B, Pratschke J, Schneeberger S, Lee WP, Brandacher G. Hemiface allotransplantation in the mouse. *Plast Reconstr Surg* 2012;129:867-70.
 27. Jiang J, Humar A, Gracia B, Zhong R. Surgical technique for vascularized ear transplantation in mice. *Microsurgery* 1998;18:42-6.
 28. Lao WW, Wang YL, Ramirez AE, Cheng HY, Wei FC. A new rat model for orthotopic abdominal wall allotransplantation. *Plast Reconstr Surg Glob Open* 2014;2:e136.
 29. Quigley MA, Fletcher DR, Zhang W, Nguyen VT. Development of a reliable model of total abdominal wall transplantation. *Plast Reconstr Surg* 2013;132:988-94.
 30. Ramirez AE, Cheng HY, Lao WW, Wang YL, Wen CJ, Wallace CG, Lin CF, Shih LY, Chuang SH, Wei FC. A novel rat full-thickness hemi-abdominal wall/hindlimb osteomyocutaneous combined flap: influence of allograft mass and vascularized bone marrow content on vascularized composite allograft survival. *Transpl Int* 2014;27:977-86.
 31. Seyam RM, Kattan SA, Assad LW, El-Sayed RM, Almohanna FH. Penile autotransplantation in rats: an animal model. *Urol Ann* 2013;5:255-8.
 32. Akyurek M, Ozkan O, Safak T, Ozgentas HE, Dunn RM. The penile flap in the rat: description and autotransplantation. *Ann Plast Surg* 2005;55:94-100; discussion 101.
 33. Koga H, Yamataka A, Wang K, Kato Y, Lane GJ, Kobayashi H, Sueyoshi N, Miyano T. Experimental allogeneic penile transplantation. *J Pediatr Surg* 2003;38:1802-5.
 34. Sonmez E, Nasir S, Siemionow M. Penis allotransplantation model in the rat. *Ann Plast Surg* 2009;62:304-10.
 35. Kisu I, Banno K, Mihara M, Hara H, Umene K, Adachi M, Nogami Y, Aoki D. A surgical technique using the ovarian vein in non-human primate models of potential living-donor surgery of uterus transplantation. *Acta Obstet Gynecol Scand* 2015;94:942-8.
 36. Kisu I, Mihara M, Banno K, Hara H, Masugi Y, Araki J, Iida T, Yamada Y, Kato Y, Shiina T, Suganuma N, Aoki D. Uterus allotransplantation in cynomolgus macaque: a preliminary experience with non-human primate models. *J Obstet Gynaecol Res* 2014;40:907-18.
 37. Johannesson L, Enskog A, Mølne J, Diaz-Garcia C, Hanafy A, Dahm-Kähler P, Tekin A, Tryphonopoulos P, Morales P, Rivas K, Ruiz P, Tzakis A, Olausson M, Brännström M. Preclinical report on allogeneic uterus transplantation in non-human primates. *Hum Reprod* 2013;28:189-98.
 38. Wranning CA, Dahm-Kähler P, Mølne J, Nilsson UA, Enskog A, Brännström M. Transplantation of the uterus in the sheep: oxidative stress and reperfusion injury after short-time cold storage. *Fertil Steril* 2008;90:817-26.
 39. Saso S, Petts G, David AL, Thum MY, Chatterjee J, Vicente JS, Marco-Jimenez F, Corless D, Boyd M, Noakes D, Lindsay I, Del Priore G, Ghaem-Maghani S, Smith JR. Achieving an early pregnancy following allogeneic uterine transplantation in a rabbit model. *Eur J Obstet Gynecol Reprod Biol* 2015;185:164-9.
 40. Gonzalez-Pinto IM, Tryphonopoulos P, Avison DL, Nishida S, Tekin A, Santiago S, Tzakis AG. Uterus transplantation model in sheep with heterotopic whole graft and aorta and cava anastomoses. *Transplant Proc* 2013;45:1802-4.
 41. Ramirez ER, Ramirez DK, Pillari VT, Vasquez H, Ramirez HA. Modified uterine transplant procedure in the sheep model. *J Minim Invasive Gynecol* 2008;15:311-4.
 42. Wei L, Xue T, Yang H, Zhao GY, Zhang G, Lu ZH, Huang YH, Ma XD, Liu HX, Liang SR, Yang F, Chen BL. Modified uterine allotransplantation and immunosuppression procedure in the sheep model. *PLoS One* 2013;8:e81300.
 43. Gauthier T, Bertin F, Fourcade L, Maubon A, Saint Marcoux F, Piver P, Marquet P, Pommepuy I, Plainard X, Couquet C, Cornuejols MJ, Essig M, Aubard Y. Uterine allotransplantation in ewes using an aortocava patch. *Hum Reprod* 2011;26:3028-36.
 44. Saso S, Hurst S, Chatterjee J, Kuzmin E, Thum Y, David AL, Hakim N, Corless DJ, Boyd M, Noakes DE, Lindsay I, Ghaem-Maghani S, Del Priore G, Smith JR. Test of long-term uterine survival after allogeneic transplantation in rabbits. *J Obstet Gynaecol Res* 2014;40:754-62.
 45. Wranning CA, Akhi SN, Kurlberg G, Brännström M. Uterus transplantation in the rat: model development, surgical learning and morphological evaluation of healing. *Acta Obstet Gynecol Scand* 2008;87:1239-47.
 46. Diaz-Garcia C, Akhi SN, Martínez-Varea A, Brännström M. The effect of warm ischemia at uterus transplantation in a rat model. *Acta Obstet Gynecol Scand* 2013;92:152-9.
 47. Jiga LP, Lupu CM, Zoica BS, Ionac M. Experimental model of heterotopic uterus transplantation in the laboratory rat. *Microsurgery* 2003;23:246-50.
 48. Groth K, Akhi SN, Mølne J, Wranning CA, Brännström M. Effects of immunosuppression by cyclosporine A on allogeneic uterine transplant in the rat. *Eur J Obstet Gynecol Reprod Biol* 2012;163:97-103.
 49. Akhi SN, Diaz-Garcia C, El-Akouri RR, Wranning CA, Mølne J, Brännström M. Uterine rejection after allogeneic uterus transplantation in the rat is effectively suppressed by tacrolimus. *Fertil Steril* 2013;99:862-70.
 50. Diaz-Garcia C, Akhi SN, Wallin A, Pellicer A, Brännström M. First report on fertility after allogeneic uterus transplantation. *Acta Obstet Gynecol Scand* 2010;89:1491-4.
 51. Racho El-Akouri R, Kurlberg G, Dindelegan G, Mølne J, Wallin A, Brännström M. Heterotopic uterine transplantation by vascular anastomosis in the mouse. *J Endocrinol* 2002;174:157-66.
 52. Parkening TA, Collins TJ, Elder FF. Orthotopic ovarian transplantations in young and aged C57BL/6J mice. *Biol Reprod* 1985;32:989-97.
 53. Wranning CA, El-Akouri RR, Groth K, Mølne J, Parra AK, Brännström M. Rejection of the transplanted uterus is suppressed by cyclosporine A in a semi-allogeneic mouse model. *Hum Reprod* 2007;22:372-9.
 54. Cendales LC, Xu H, Bacher J, Eckhaus MA, Kleiner DE, Kirk AD. Composite tissue allotransplantation: development of a preclinical model in nonhuman primates. *Transplantation* 2005;80:1447-54.
 55. Kiermeir DM, Meoli M, Müller S, Abderhalden S, Vögelin E, Constantinescu MA. Evaluation of a porcine whole-limb heterotopic autotransplantation model. *Microsurgery* 2013;33:141-7.
 56. Solla F, Pan H, Watrelot D, Leveneur O, Dubernard JM, Gazarian A. Composite tissue allotransplantation in newborns: a swine model. *J Surg Res* 2013;179:e235-43.

57. Kuo YR, Sacks JM, Lee WP, Wu WS, Kueh NS, Yao SF, Chiang YC. Porcine heterotopic composite tissue allograft transplantation using a large animal model for preclinical studies. *Chang Gung Med J* 2006;29:268-74.
58. Ren X, Shirbacheh MV, Ustüner ET, Zdichavsky M, Edelstein J, Maldonado C, Breidenbach WC, Frank J, Tobin GR, Jones JW, Barker JH. Osteomyocutaneous flap as a preclinical composite tissue allograft: swine model. *Microsurgery* 2000;20:143-9.
59. Ustüner ET, Majzoub RK, Ren X, Edelstein J, Maldonado C, Perez-Abadía G, Breidenbach WC, Barker JH. Swine composite tissue allotransplant model for preclinical hand transplant studies. *Microsurgery* 2000;20:400-6.
60. Kremer T, Giusti G, Friedrich PF, Willems W, Bishop AT, Giessler GA. Knee joint transplantation combined with surgical angiogenesis in rabbits--a new experimental model. *Microsurgery* 2012;32:118-27.
61. Ogur S, Cinar C, Ozturk C, Yildirim I. A new composite flap model in the rat: combined cremaster muscle and pubic bone flap. *Ann Plast Surg* 2008;60:692-7.
62. Adamson LA, Huang WC, Breidenbach WC, Rahhal D, Xu H, Huang Y, Pidwell DJ, Wei FC, Tobin G, Ildstad ST. A modified model of hindlimb osteomyocutaneous flap for the study of tolerance to composite tissue allografts. *Microsurgery* 2007;27:630-6.
63. Sacks JM, Kuo YR, Horibe EK, Hautz T, Mohan K, Valerio IL, Lee WP. An optimized dual-surgeon simultaneous orthotopic hind-limb allotransplantation model in rats. *J Reconstr Microsurg* 2012;28:69-75.
64. Tang J, Zhu H, Luo X, Li Q, Levin LS, Tintle SM. A vascularized elbow allotransplantation model in the rat. *J Shoulder Elbow Surg* 2015;24:779-86.
65. Nasir S, Klimczak A, Sonmez E, Bozkurt M, Gibson S, Siemionow M. New composite tissue allograft model of vascularized bone marrow transplant: the iliac osteomyocutaneous flap. *Transpl Int* 2010;23:90-100.
66. Leto Barone AA, Leonard DA, Torabi R, Mallard C, Glor T, Scalea JR, Randolph MA, Sachs DH, Cetrulo CL Jr. The gracilis myocutaneous free flap in swine: an advantageous preclinical model for vascularized composite allograft transplantation research. *Microsurgery* 2013;33:51-5.
67. Leonard DA, Kurtz JM, Mallard C, Albritton A, Duran-Struuck R, Farkash EA, Crepeau R, Matar A, Horner BM, Randolph MA, Sachs DH, Huang CA, Cetrulo CL Jr. Vascularized composite allograft tolerance across MHC barriers in a large animal model. *Am J Transplant* 2014;14:343-55.
68. Mathes DW, Noland M, Graves S, Schlenker R, Miwongtum T, Storb R. A preclinical canine model for composite tissue transplantation. *J Reconstr Microsurg* 2010;26:201-7.
69. Yang J, Erdmann D, Chang JC, Komatsu I, Zhang Y, Wang D, Hodavance MS, Hollenbeck ST, Levinson H, Klitzman B, Levin LS. A model of sequential heart and composite tissue allotransplant in rats. *Plast Reconstr Surg* 2010;126:80-6.